Volume 4 | Issue 3 | 2024

Journal of

Clinical & Medical Images Case Reports

Open Access | Clinical Image

Idiopathic mooren ulcer: About a case

*Corresponding Author: Anass Boujaada Email: anass.boujaada@gmail.com

Anass Boujaada*; Younes Tlemçani; Lobna Robbana; Louai Serghini; Abdallah Elhassan

Ophtalmology "B" Department, Specialties Hospital – IBN SINA Hospital University Center, Rabat, Morocco.

Received: Apr 01, 2024 **Accepted:** May 06, 2024

Published Online: May 13, 2024

Copyright: © **Boujaada A** (2024). This Article is distributed under the terms of Creative Commons Attribution 4.0 International License.

Cite this article: Boujaada A, Tlemçani Y, Robbana L, Serghini L, Elhassan A. Idiopathic Mooren Ulcer: About a case. J Clin Med Images Case Rep. 2024; 4(3): 1679.

Keywords: Mooren ulcer; Autoimmune disease.

Description

We report the case of a 58-year-old patient with no particular pathological history who presented with a unilateral, peripheral, hollowing and circumferential corneal ulcer without healthy cornea interval with intense conjunctival hyperemia. The ulcer was treated with antibiotics and healed but without improvement. An etiological assessment did not reveal any other etiology. The introduction of topical corticosteroid therapy brought improvement but with an increase in symptoms when treatment was stopped.

The patient underwent conjunctival resection with introduction of systemic corticosteroid therapy which led to an improvement in his symptoms.

The exact causes of Mooren's ulcer are not completely understood, but it is generally considered an autoimmune disease. It must be suspected in the presence of a peripheral corneal ulcer not responding to usual treatment.

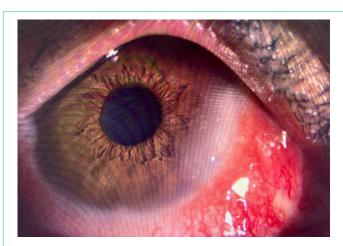

Figure 1: Photograph of the anterior segment presenting an idiopathic mooren ulcer.